

Case Report

Open Access, Volume 3

A rare case of hydralazine-induced diffuse alveolar hemorrhage

Angela Xue¹; Adele Bernard¹; Vanessa Moreno²; Lindsey Phillips¹; Evan Raff^{1*}

¹Department of Medicine, The University of North Carolina at Chapel Hill School of Medicine, Chapel Hill, NC, USA. ²Department of Pathology and Laboratory Medicine, University of North Carolina School of Medicine, Chapel Hill, NC, USA.

*Corresponding Author: Evan Raff

Department of Medicine, Division of Hospital Medicine, University of North Carolina School of Medicine, 101 Manning Drive, Campus Box 7085, Chapel Hill, NC 27599-7085, USA.

Tel: 1-984-974-1931; Email: evan_raff@med.unc.du

Received: Aug 03, 2023 Accepted: Sep 06, 2023 Published: Sep 13, 2023 Archived: www.jclinmedimages.org Copyright: © Raff E (2023).

Keywords: Hydralazine; ANCA associated vasculitis; ANCA; ANCA associated vasculitide; ANCA associated vasculitides; glomerulonephritis.

Abstract

Background: Hydralazine-induced anti-neutrophil cytoplasmic antibody vasculitis may occur any time after hydralazine initiation. General internists should recognize diffuse alveolar hemorrhage as a rare complication of this condition, as early treatment reduces the associated high risk of mortality.

Case report: We describe the case of an 82-year-old female with diastolic heart failure who presented with one-month worsening dyspnea on exertion and one week of scant hemoptysis and fatigue. Her medications included aspirin and hydralazine. She was hypoxic with bilateral expiratory wheezes on exam. Labs showed new anemia, elevated creatinine, proteinuria, and hematuria. Chest computed tomography showed asymmetric bilateral upper lobe ground glass attenuation superimposed on interlobular septal thickening and intralobular lines. Further testing showed positive anti-neutrophil cytoplasmic antibody (ANCA), anti-nuclear antibody, perinuclear anti-neutrophil cytoplasmic antibody (p-ANCA), and anti-myeloperoxidase ANCA (anti-MPO-ANCA) antibody. Renal biopsy revealed MPO-ANCA, pauci-immune, necrotizing and crescentic glomerulonephritis. She was diagnosed with Diffuse Alveolar Hemorrhage (DAH) secondary to hydralazine-induced ANCA Associated Vasculitis (AAV).

Conclusion: Hydralazine is an antihypertensive medication with known potential for autoimmune reactions. Of these, AAV is a rare sequela mediated by anti-MPO and most commonly affects the kidneys. In rare circumstances, patients with AAV can develop pulmonary-renal syndrome, resulting in both glomerulonephritis and DAH with an associated high risk of mortality. Diagnosis requires a high index of suspicion in patients with acute kidney injury of unclear etiology. Early diagnosis through immune work-up and kidney biopsy should be pursued, as prompt recognition of the vasculitis, cessation of hydralazine, immunosuppression, and early plasma-exchange are essential to an improved prognosis. **Citation:** Xue A, Bernard A, Moreno V, Phillips L, Raff E. A rare case of hydralazine-induced diffuse alveolar hemorrhage. Open J Clin Med Images. 2023; 3(2): 1136.

Background

Hydralazine is an arterial vasodilator commonly used to treat hypertensive emergency and essential hypertension refractory to first-line anti-hypertensives, such as calcium channel blockers, angiotensin-converting enzyme inhibitors, etc [1,2]. Specifically, intravenous hydralazine is frequently utilized in hospitals for non-urgent cases of hypertension, although has been found to cause variable pressure-lowering effects and an increased risk of hypotension [3]. Oral hydralazine in combination with isosorbide nitrate has been shown to provide mortality benefits among African American individuals with heart failure with reduced ejection fraction (HFrEF) [4].

Although generally well-tolerated, hydralazine can induce anti-neutrophil cytoplasmic antibody-associated glomerulonephritis (ANCA-associated GN) with a rapidly progressive clinical course mixed with extrarenal symptoms such as arthralgia, pleuropulmonary disease, and cutaneous vasculitis [5,6]. Pulmonary hemorrhage is an extrarenal complication associated with an increased mortality risk; this condition is termed pulmonary-renal syndrome (PRS) [7-9]. In rare cases, hydralazineinduced ANCA-assocaited GN can lead to diffuse alveolar hemorrhage (DAH) requiring immediate medical intervention [8,10].

In this report, we present the case of an 82-year-old woman with a one-month history of worsening dyspnea on exertion and a one-week history of scant hemoptysis and fatigue who was found to have hydralazine-induced ANCA-associated GN leading to DAH. Despite treatment with plasma exchange and cyclophosphamide, she unfortunately passed from hypoxic respiratory failure.

Hydralazine-induced ANCA-Associated Vasculitis (AAV) may occur at any time after hydralazine initiation [5]. General internists should recognize DAH as a rare but serious complication of this condition, as early treatment reduces the associated high risk of mortality.

Case report

An 82-year-old female presented to the emergency department with one-month of worsening dyspnea on exertion and one-week of scant hemoptysis and fatigue. Her past medical history included heart failure with preserved ejection fraction, chronic obstructive pulmonary disease, gastroesophageal reflux disease, depression, hypertension, and carotid stenosis statuspost endarterectomy. She denied tuberculosis risk factors, night sweats, weight loss, fevers, or skin, joint, or urinary changes. She was fully vaccinated against COVID-19. Her medications included aspirin, hydralazine, amlodipine, amoxicillin, azelastine, carvedilol, furosemide, losartan, rosuvastatin, sertraline, and spironolactone. Her medical history and social history were otherwise unremarkable.

Upon admission, she was afebrile, hypertensive with a blood pressure of 180/68 mmHg, and hypoxic with an oxygen saturation of 85% on room air. Physical examination was significant for diffuse bilateral expiratory wheezes. Labs showed anemia (hemoglobin 9.8 g/dL with a historical baseline of 12 g/dL), an elevated creatinine (1.3 mg/dL with a historical baseline of 0.9 mg/dL), proteinuria (30 mg/dL), and hematuria (71 red blood cells per high-power field).

Transthoracic echocardiogram showed mildly increased left ventricular wall thickness and normal function. Chest computed tomography (CT) angiography showed no pulmonary embolism but did demonstrate bilateral paracentral predominant mixed consolidative and ground glass opacities within the posterior segment of the upper and lower lobes, favoring aspiration versus underlying infectious or inflammatory etiologies. Based on her clinical swallow evaluation, oropharyngeal dysphagia and aspiration were considered less likely.

During her hospitalization, despite aggressive diuresis, discontinuation of hydralazine, and broad-spectrum antibiotic coverage for possible community-acquired pneumonia, her oxygen requirement continued to increase, progressing to a maximum of 70% fraction of inspired oxygen via high-flow nasal cannula. Worsened hypoxia in combination with persistent hemoptysis led to the clinical suspicion of DAH secondary to an underlying inflammatory condition.

Further laboratory analysis revealed positive ANCA, anti-nuclear antibody (ANA; titers of 1:640), and anti-myeloperoxidase ANCA antibody (anti-MPO-ANCA); 65.5 U/mL, reference range <21 U/mL). Antibodies to double-stranded DNA, Smith, RNP, Ro/SSA, La/SSB, Jo1, Scl70, glomerular basement membrane, and proteinase 3-ANCA (anti-PR3-ANCA) were all negative. An extensive microbiologic work-up yielded no evidence suggestive of an underlying infection. Complement 3 and 4 levels were normal. The patient's wishes were to remain "Do not resuscitate/Do not intubate", thus diagnostic bronchoscopy was deferred. She lacked the functional reserve to tolerate pulmonary function tests. A repeat chest CT showed ground glass attenuation superimposed on interlobular and intralobular lines in both right and left upper lobes (Figure 1), indicative of parenchymal hemorrhage. Renal biopsy revealed MPO-ANCA, pauciimmune, necrotizing and crescentic glomerulonephritis in 5 of 26 glomeruli (Figure 2).

In the setting of symptom onset coinciding with the start of hydralazine, positive ANCA and anti-MPO-ANCA antibodies, DAH, and necrotizing crescentic glomerulonephritis, the diagnosis of DAH secondary to hydralazine-induced AAV was established. She experienced brief but transitory respiratory improvement after initiation of high-dose methylprednisolone. Despite the addition of plasma exchange and cyclophosphamide to her treatment regimen, her condition deteriorated and she expired on comfort care.

Discussion

Hydralazine-induced AAV is an autoimmune condition that can present with interstitial lung disease, pauci-immune glomerulonephritis, and cutaneous vasculitis [5,6,11]. This condition is predominantly associated with positive p-ANCA/ anti-MPO-ANCA antibodies, though dual positivity of p-ANCA/ anti-MPO and c-ANCA/anti-PR3-ANCA antibodies are present in 40% of cases [5]. Interestingly, although primary ANCA-GN is pauci-immune on renal biopsy, hydralazine-induced AAV kidney biopsies show immune deposits and mild positive staining for mild positive staining for anti-sera specific for immunoglobulins (Ig; including IgG, IgA, or IgM) and/or complements (C1q or C3) [5]. Additionally, positive ANA, anti-histone antibodies, anti-cardiolipin IgG or IgM antibodies, and hypocomplementemia can

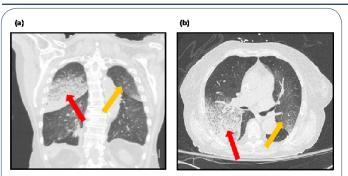

Figure 1: Coronal **(a)** and axial **(b)** chest CT demonstrating ground glass attenuation superimposed on interlobular and intralobular lines in the right (red arrow) and left (orange arrow) upper lobes, an imaging pattern associated with parenchymal hemorrhage.

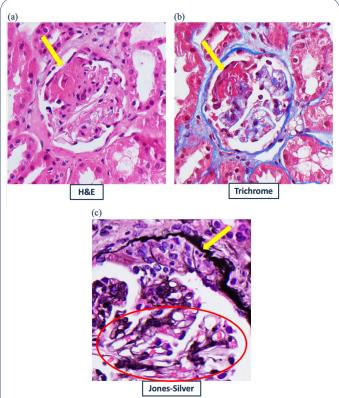

Figure 2: Renal biopsy demonstrating glomeruli with focal and segmental necrotizing lesions and disruption of basement membranes, best seen in Figures **2(a)** and **2(b)**. The necrotizing lesion is bright eosinophilic with hematoxylin and eosin (H&E) stain (yellow arrow in Figure **2(a)**) and bright red (yellow arrow in Figure **2(b)**) with trichrome stain confirming that this is fibrinoid necrosis. Figure **2(c)** shows glomeruli with cellular crescents characterized by extra-capillary hypercellularity seen on Jones-silver stain (yellow arrow). The spared glomerular tufts have no mesangial and/or endocapillary hypercellularity (red circle).

also be present in patients with hydralazine-induced AAV [5,11].

The exact pathophysiology of hydralazine-induced AAV is unknown. However, studies have shown that patients with AAV abnormally express two autoantigens: PR3 and MPO. In patients with AAV, the CpG islands in both the PR3 and MPO genes are unmethylated, leading to disrupted gene silencing and autoantigen overexpression [12]. Separately, hydralazine has been found to be a synthetic DNA methylation inhibitor [6,13]. Thus, it is hypothesized that hydralazine may inhibit DNA methylation of PR3 and MPO genes, causing overexpression of the two autoantigens, and leading to the development of hydralazineinduced AAV [6]. Symptoms associated with hydralazine-induced AAV include shortness of breath, arthralgia, myalgia, fatigue, hematuria, proteinuria, and rapidly progressive renal failure [9,11,14]. In very rare circumstances, patients with AAV can develop PRS, resulting in both GN and DAH with an associated high risk of mortality [7,15]. Research by Hogan and colleagues found that the relative risk of death for patients who developed PRS was 8.65 times greater than those who did not have PRS (95% CI: 3.36-22.2) [7].

The diagnosis of hydralazine-induced AAV requires a high index of suspicion in patients with acute kidney injury of unclear etiology. Early immune work-up and kidney biopsy should be considered. Treatment consists of hydralazine cessation and immunosuppression with corticosteroids and immunomodulatory agents (methotrexate or mycophenolate mofetil in non-life threatening AAV; cyclophosphamide or rituximab in life-threatening AAV) [8,16,17]. Plasmapheresis may be employed in severe cases (e.g., life or organ-threatening, creatinine greater than 5.7 mg/dL, severe DAH) [8]. In this case, even with all available treatments, the patient succumbed to the worsening hypoxia and persistent hemoptysis.

Conclusion

Hydralazine-induced AAV leading to DAH is extremely rare, but the exact incidence or prevalence of this condition is unknown [15]. General internists should have a high level of suspicion for hydralazine-induced AAV causing DAH in the setting of hydralazine use, acute kidney injury, new onset anemia, hemoptysis, and hypoxemia. Given the high associated mortality in cases of PRS, prompt recognition of the condition, cessation of hydralazine, initiation of immunosuppression, and early plasma exchange are essential to an improved prognosis.

Declarations

The abstract was previously presented as a conference abstract at The Society of Hospital Medicine Converge 2023 on March 28, 2023, and as an oral presentation at the American College of Physicians Internal Medicine Meeting 2023 on April 29, 2023. The abstract was also published in the Journal of Hospital Medicine on June 7, 2023. All copyrights remain with the authors.

Sources of financial support or conflicts of interest: None.

Patient consent: No consent required since no patient face is visible in the figures used in the manuscript.

References

- Herman LL, Bruss ZS, Tivakaran VS. Hydralazine. In: StatPearls [Internet]. Treasure Island (FL): StatPearls Publishing; 2023. PMID: 29262006.
- McComb MN, Chao JY, Ng TM. Direct Vasodilators and Sympatholytic Agents. J Cardiovasc Pharmacol Ther. 2016; 21: 3-19.
- Campbell P, Baker WL, Bendel SD, White WB. Intravenous hydralazine for blood pressure management in the hospitalized patient: Its use is often unjustified. J Am Soc Hypertens. 2011; 5: 473-7.
- Ziaeian B, Fonarow GC, Heidenreich PA. Clinical Effectiveness of Hydralazine-Isosorbide Dinitrate in African-American Patients With Heart Failure. JACC Heart Fail. 2017; 5: 632-639.
- 5. Santoriello D, Bomback AS, Kudose S, et al. Anti-neutrophil cytoplasmic antibody associated glomerulonephritis complicating

treatment with hydralazine. Kidney Int. 2021; 100: 440-446.

and vasculitis. Semin Arthritis Rheum. 2018; 48: 283-287.

- Pendergraft WF, Niles JL. Trojan horses: Drug culprits associated with antineutrophil cytoplasmic autoantibody (ANCA) vasculitis. Curr Opin Rheumatol. 2014; 26: 42-9.
- Hogan SL, Nachman PH, Wilkman AS, Jennette JC, Falk RJ. Prognostic markers in patients with antineutrophil cytoplasmic autoantibody-associated microscopic polyangiitis and glomerulonephritis. J Am Soc Nephrol. 1996; 7: 23-32.
- 8. Doughem K, Battisha A, Sheikh O, et al. Hydralazine-Induced ANCA Associated Vasculitis (AAV) Presenting with Pulmonary-Renal Syndrome (PRS): A Case Report with Literature Review. Curr Cardiol Rev. 2021; 17: 182-187.
- Yokogawa N, Vivino FB. Hydralazine-induced autoimmune disease: Comparison to idiopathic lupus and ANCA-positive vasculitis. Mod Rheumatol. 2009; 19: 338-47.
- 10. Park MS. Diffuse alveolar hemorrhage. Tuberc Respir Dis (Seoul). 2013; 74: 151-62.
- 11. Kumar B, Strouse J, Swee M, Lenert P, Suneja M. Hydralazine-associated vasculitis: Overlapping features of drug-induced lupus

- 12. Ciavatta DJ, Yang J, Preston GA, et al. Epigenetic basis for aberrant upregulation of autoantigen genes in humans with ANCA vasculitis. J Clin Invest. 2010; 120: 3209-19.
- De la Cruz-Hernández E, Perez-Plasencia C, Pérez-Cardenas E, et al. Transcriptional changes induced by epigenetic therapy with hydralazine and magnesium valproate in cervical carcinoma. Oncol Rep. 2011; 25: 399-407.
- 14. Gandhi P, Khurana B, Munjal RS, Sekar A, Gandhi RG. Hydralazine-Induced Vasculitis. Cureus. 2023; 15: e35306.
- 15. Aeddula NR, Pathireddy S, Ansari A, Juran PJ. Hydralazine-associated antineutrophil cytoplasmic antibody vasculitis with pulmonary-renal syndrome. BMJ Case Rep. 2018; 2018.
- Hogan JJ, Markowitz GS, Radhakrishnan J. Drug-induced glomerular disease: Immune-mediated injury. Clin J Am Soc Nephrol. 2015; 10: 1300-10.
- 17. Jones RB, Tervaert JW, Hauser T, et al. Rituximab versus cyclophosphamide in ANCA-associated renal vasculitis. N Engl J Med. 2010; 363: 211-20.