

Clinical Image

Open Access, Volume 3

The "Dagger Sign": A classic sign in abdominal radiology

Christopher Zoppo1*; Trenton Taros1; Byron Chen2

¹University of Massachusetts Chan School of Medicine, USA.

²Department of Radiology, University of Massachusetts Memorial Medical Center, USA.

*Corresponding Author: Christopher Zoppo

University of Massachusetts Chan School of Medicine,

Email: Christopher.Zoppo@umassmed.edu

Received: Feb 10, 2023 Accepted: Mar 09, 2023 Published: Mar 17, 2023

Archived: www.jclinmedimages.org Copyright: © Zoppo C (2023).

Clinical image description

Ankylosing Spondylitis (AS) is one of the seronegative spondyloarthropathies, a group of inflammatory spine conditions that are characterized by similar clinical features but with variable immunological markers [1]. AS has been linked to the HLA-B27 subtype of MHC class I molecules, and most commonly presents in men in their 20s. This condition can cause a significant amount of pain, but treated with NSAIDs is often first line [2].

On frontal radiographs, "Dagger sign" is the radiodense line that can be seen in some cases of ankylosing spondylitis [3]. This is due to ossification of the interspinous or supraspinous ligament (Figure 2). The corresponding sign is so named because the ossificiation is linear and tapers to a sharp point like that of a dagger (Figure 1). The dagger sign classically occurs in the lumbar region of the spine.

The dagger sign tends to be a late finding in ankylosing spondylitis, and it is common to see other classic signs of ankylosing spondylitis in conjunction with it. The "bamboo" sign gives the spine a bamboo-like shape when syndesmophytes form on the annulus puplosis [4]. Romanus lesions are erosion of the corner of the annulus fibrosis near vertebral endplates, which may subsequently sclerose and give a "shiny corner" appearance.



Figure 1: Steel dagger with handle of brass and wood.

Citation: Zoppo C, Taros T, Chen B. The "Dagger Sign": A classic sign in abdominal radiology. Open J Clin Med Images. 2023; 3(1): 1102.

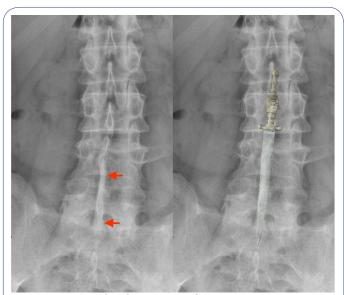

Figure 2: On the left, a frontal X-ray of the lower lumbar spine displays dagger sign (red arrows). On the right, a dagger is overlaid on the image to accentuate the finding.

Declarations

Ethical standards: The authors have no disclosures, financial or otherwise, to report.

Funding: N/A

Conflicts of interest/financial disclosures: N/A

Acknowledgments: N/A
Trial Registration: N/A

References

- Braun J, Sieper J. Ankylosing spondylitis. The Lancet. 2007; 369: 1379-1390.
- 2. Zhu W, He X, Cheng K, et al. Ankylosing spondylitis: etiology, pathogenesis, and treatments. Bone Res. 2019; 7: 22.
- Dixon AStJ, Lience E. Sacro-iliac Joint in Adult Rheumatoid Arthritis and Psoriatic Arthropathy. Ann Rheum Dis. 1961; 20: 247-257.
- 4. Bennett DL, Ohashi K, El-Khoury GY. Spondyloarthropathies: ankylosing spondylitis and psoriatic arthritis. Radiol Clin North Am. 2004; 42: 121-134.

www.jclinmedimages.org Page 2